

PLABABLE

GEMS 

VERSION 1.0

RADIOLOGY



Key Abdominal USG Findings

PCOS:

- Presence of multiple follicles in the ovary
- Enlarged ovary

Molar pregnancy:

- **Snowstorm or bunch of grapes** appearance in the uterus
- Enlarged uterus



Dermoid cyst:

- Tip of the iceberg sign

Ovarian endometrioma or chocolate cyst:

- Ground-glass echoes
- Thick-walled unilocular cyst

Tubo-ovarian abscess:

- Multilocular septations
- Irregular thick walls

MRI Spine

Malignant spinal cord compression

Features

- Back pain
- **Neurological symptoms**
 - Urinary retention or faecal incontinence
 - Loss of sensation
 - Weakness of the limbs
- **History of cancer**
 - Prostate
 - Breast
 - Multiple Myeloma
- Immediate Investigation: **MRI whole spine**

Cauda equina syndrome

Features

- Back pain
- **Neurological symptoms**
 - Urinary retention or faecal incontinence
 - Saddle paresthesia
 - Weakness of the limbs
- Immediate Investigation: **MRI spine**

Ultrasound abdomen

Cholecystitis and ascending cholangitis

- Ultrasound abdomen

Pleural Effusion

Types

- **Hydrothorax** - Serous (pneumonia)
- **Haemothorax** - Blood (trauma)
- **Chylothorax** - Lymph (localised empyema)
- **Pyothorax** - Pus (pneumonia)

Examination

- Dullness to percussion
- Absent breath sounds on auscultation



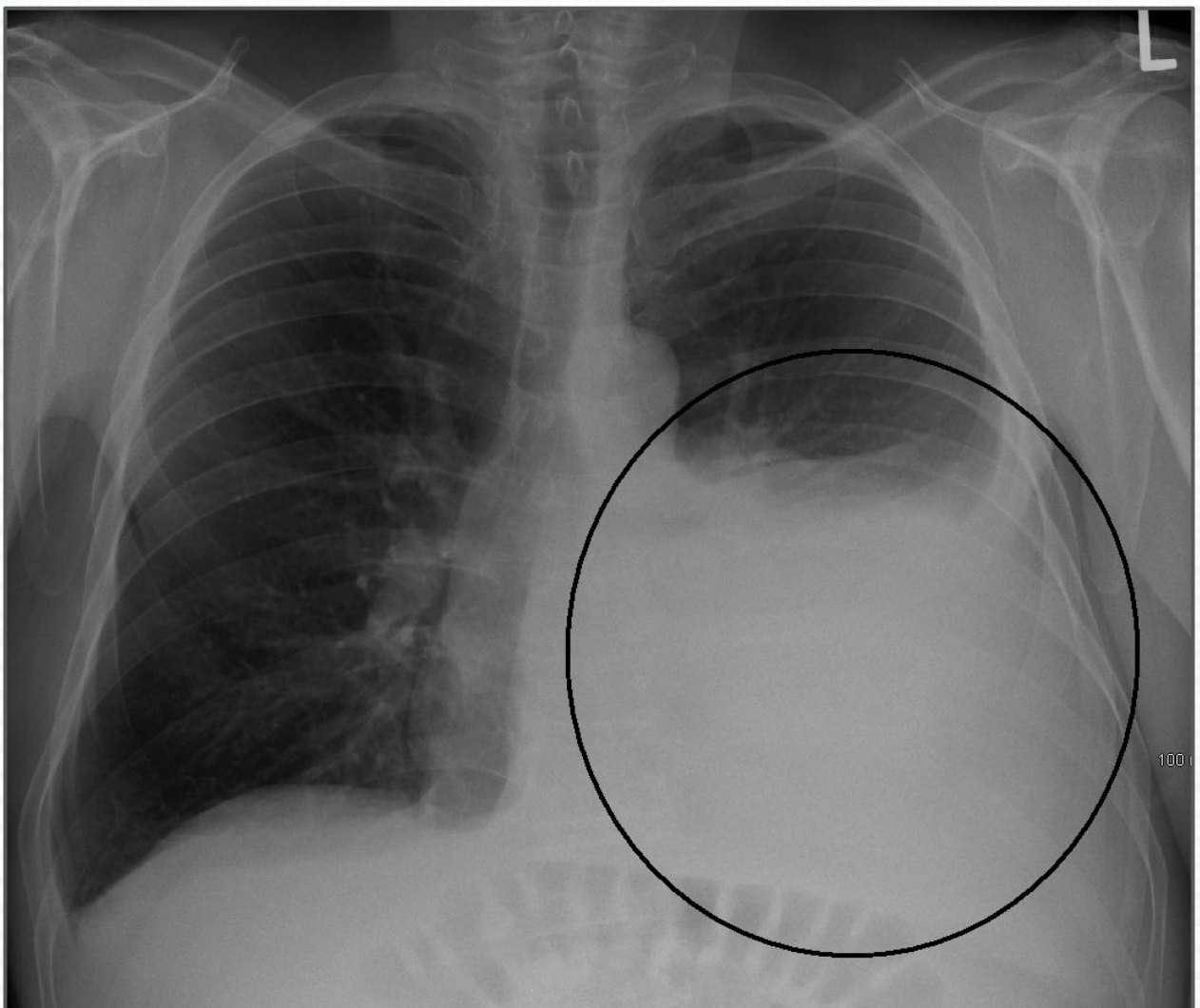

Superior Vena Cava Syndrome

Obstruction of the SVC by either tumour or clot

Presentation

- Dilated superficial veins of neck, arms and anterior chest wall
- Oedema of the face, neck and upper limb
- Difficulty breathing
- Weight loss and smoking in case of cancer

Investigations

- Chest X-ray - may reveal a tumour
- Contrast enhanced CT - investigation of choice

Management

- Stenting / angioplasty
- Treatment of specific cancer

Superior Vena Cava Syndrome

Brain trainer:

A 45 year old chronic smoker developed shortness of breath and headache for the past several weeks. On examination there is swelling of his arms and face, and distension of his neck and upper chest veins and is not pulsatile.

- Most likely Dx → **SVC obstruction**
- Most appropriate investigation → **Contrast enhanced CT chest**
- Treatment of choice → **Endovascular stenting**



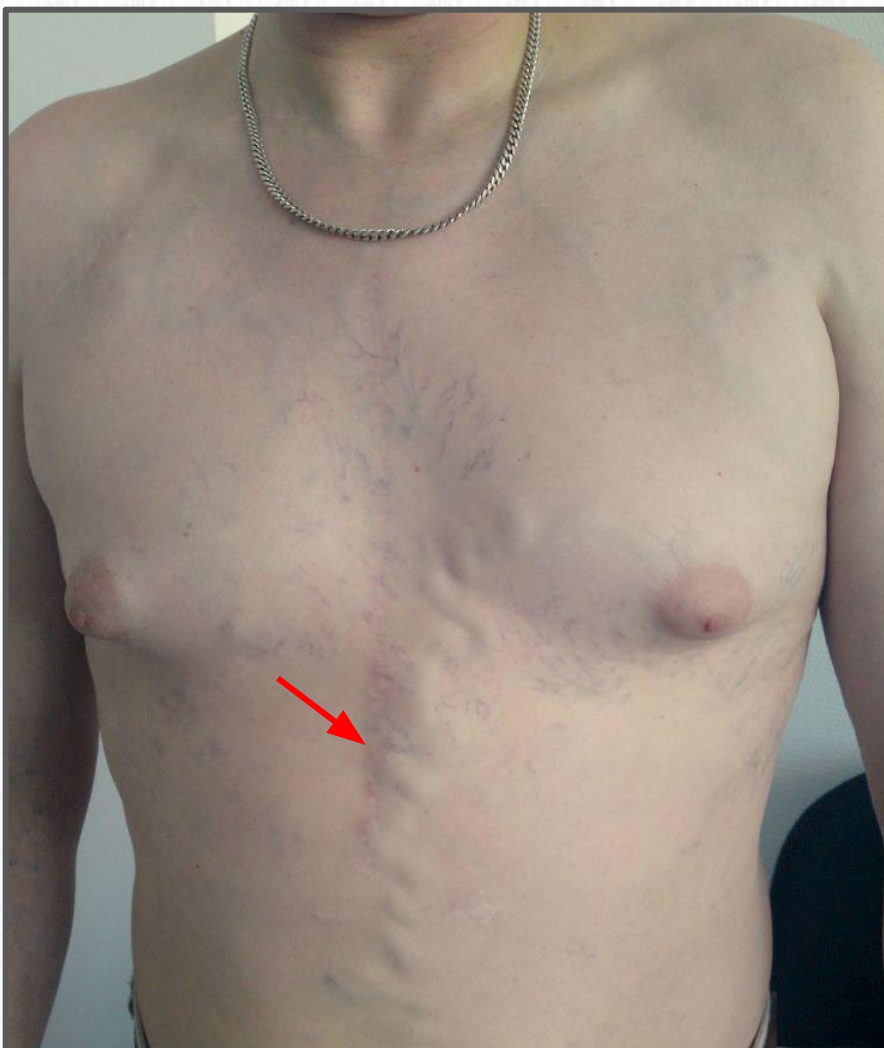

Dilated
superficial veins
in a case of
SVC syndrome

Pancoast Syndrome

Superior sulcus or apical tumour of the lung causing compression of the nearby structures

Presentation

Mnemonic:
HORNY
PAMELA

- **Horner's syndrome:**
 - **P**tosis (drooping of eyelid)
 - **A**nhidrosis (lack of sweating)
 - **M**iosis (constriction of pupils)
 - **E**nophthalmos (sunken eyeball)
 - **L**oss of ciliospinal reflex
- Shoulder and arm pain
- Atrophy of intrinsic muscles of hand
- SVC syndrome

Management is by surgical resection of the tumour



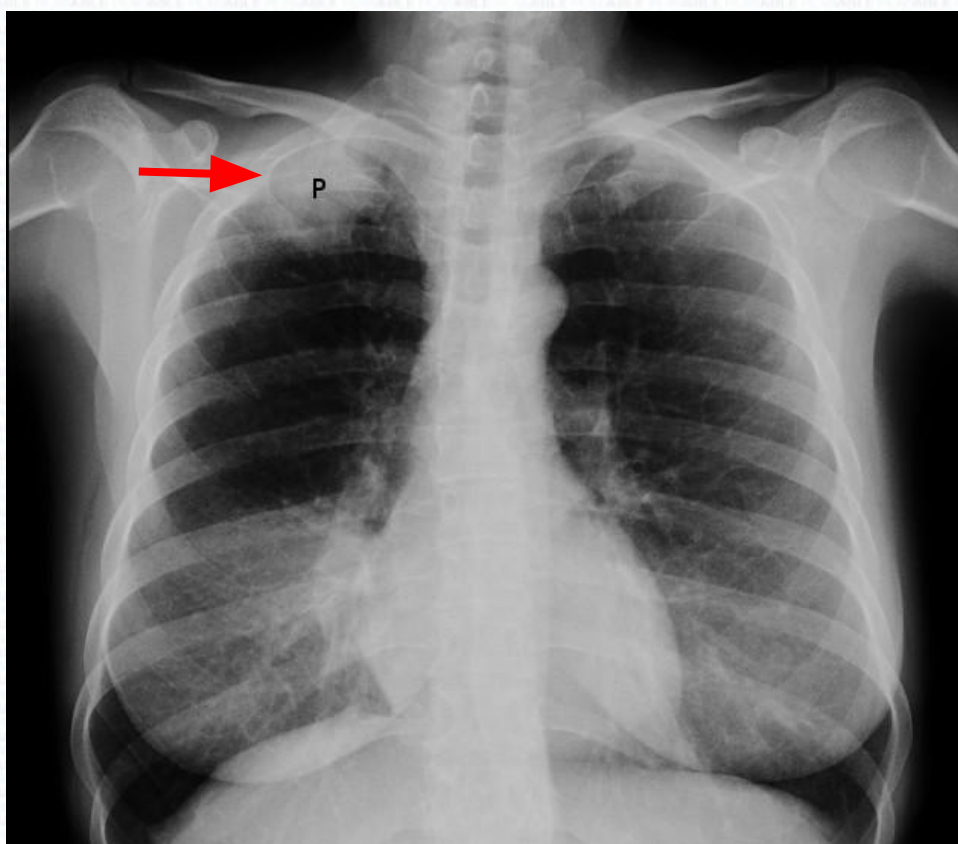

Tests for Pulmonary Embolism



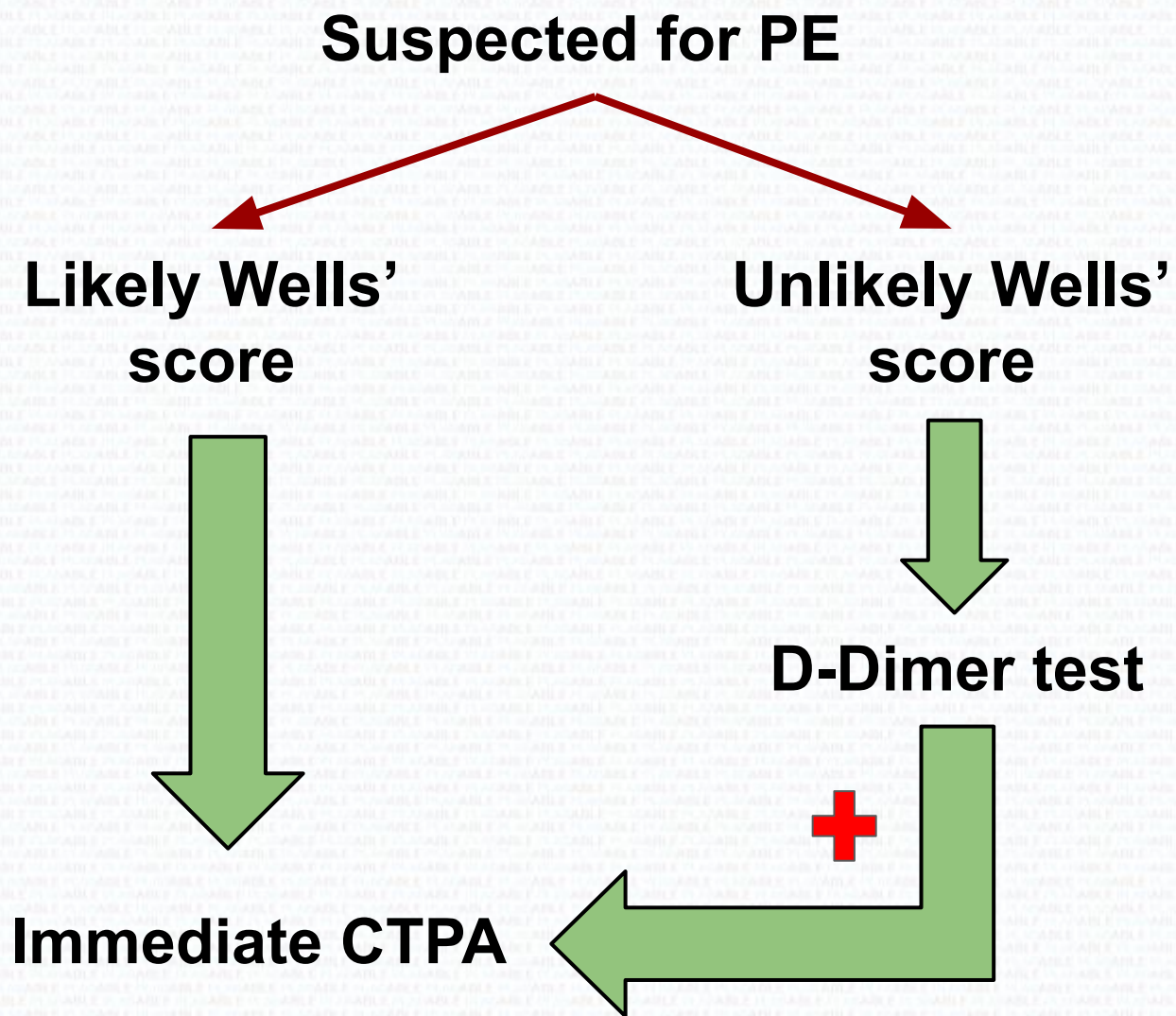

*CTPA - CT Pulmonary Angiography

- Allergy to contrast media
- Renal impairment
- High risk from irradiation (**pregnancy**)

OFFER

Ventilation perfusion scan

Image Attributions

[https://commons.wikimedia.org/wiki/File:Diagram_showing_a_build_up_of_fluid_in_the_lining_of_the_lungs_\(pleural_effusion\)_CRUK_054.svg](https://commons.wikimedia.org/wiki/File:Diagram_showing_a_build_up_of_fluid_in_the_lining_of_the_lungs_(pleural_effusion)_CRUK_054.svg)

Cancer Research UK CC BY-SA 4.0

<https://en.wikipedia.org/wiki/File:Effusionhalf.PNG>

James Heilman, MD CC BY-SA 3.0

<https://commons.wikimedia.org/wiki/File:Superior.vena.cava.syndrome.aak.jpg>

EMAHkempny CC BY-SA 4.0

https://commons.wikimedia.org/wiki/File:Pancoast_Tumor_1.jpg

Jmarchn CC BY-SA 3.0